

Contents lists available at BIOSFER

BIOSFER: JURNAL TADRIS BIOLOGI

<u>p-ISSN: 2086-5945</u> (print), <u>e-ISSN: 2580-4960</u> (online), <u>DOI 10.24042/biosfer</u> http://ejournal.radenintan.ac.id/index.php/biosfer/index



The Effectiveness of Ethanol Extract in Muli Banana Peels (Musa Acuminata) to Heal Cut Wounds in Mice (Mus Musculus L.)

Eriola Maulidya^{1*}, M. Kanedi², Yulianty³, Eti Ernawiati⁴

1, 2, 3, 4 Biologi FMIPA, Universitas Lampung, Indonesia

ARTICLE INFO

Article History

Received : April 17th, 2020 Accepted : May 19th, 2020 Published : June 29th, 2020

Keywords:

Bananas; Wound healing; Mice

*Correspondence Address: eriolamaulidya97@gmail.com

ABSTRACT

Muli banana peels contain flavonoids, saponins, and tannins that foster the process of wound healing. The purpose of this study was to determine the effect of ethanol extract in muli banana peels (*Musa acuminata*) on cut wounds healing process in mice (*Mus musculus*). The study design was the completely randomized design by using 24 male mice which were divided into 6 groups, namely (K+, K-, P1, P2, P3, and P4). Each treatment consisted of 4 mice. All groups of mice were treated with a 1 cm cut wound on the back. The K+ group as the positive control group were applied with povidone-iodine, the K- group as the negative control group were applied with distilled water, the P1 group was applied with a concentration of 10% extract, the P2 group with 20% extract, the P3 group with 30% extract, and the P4 group with 40% extract for 14 days. On the 15th day, histological slides were made by taking 1 sample from each group. The results showed that the ethanol extract of muli banana peels played a role in the cut wound healing process.

Uji Efektivitas Ekstrak Etanol Kulit Buah Pisang Muli (Musa Acuminata) Terhadap Penyembuhan Luka Sayat Pada Mencit (Mus Musculus L.)

Abstrak: Kulit buah pisang muli mengandung senyawa flavonoid, saponin dan tanin yang memiliki peranan dalam proses penyembuhan luka. Tujuan dari penelitian ini adalah untuk mengetahui pengaruh pemberian ekstrak etanol kulit buah pisang muli (Musa acuminata) terhadap proses penyembuhan luka sayat pada mencit (Mus musculus). Rancangan penelitian yang digunakan adalah rancangan acak lengkap, menggunakan 24 ekor mencit jantan yang dibagi menjadi 6 kelompok yaitu (K+, K-, P1, P2, P3, P4) dengan masing- masing perlakuan terdiri dari 4 mencit. Semua kelompok mencit diberi perlakuan luka pada punggung sepanjang 1 cm. Kelompok K+ sebagai kontrol positif dioleskan povidone iodine, kelompok K- sebagai kontrol negatif dioleskan aquades, kelompok P1 dioleskan ekstrak konsentrasi 10%, kelompok P2 dioleskan ekstrak konsentrasi 20%, kelompok P3 dioleskan ekstrak konsentrasi 30%, dan kelompok P4 dioleskan ekstrak konsentrasi 40% selama 14 hari. Pembuatan preparat histologi dilakukan pada hari ke 15 dengan mengambil 1 sampel dari tiap kelompok. Hasil penelitian menunjukan bahwa ekstrak etanol kulit buah pisang muli berperan dalam proses penyembuhan luka sayat yang dilihat dari gambaran histologi lebih baik dibandingkan kelompok kontrol.

INTRODUCTION

The skin is the largest organ because it encloses the entire outer surface of the body (Muthia, Titin, & Neneng, 2019). The thicker skin is located on the back, shoulders, soles of the feet, palms, and buttocks (Putrinda, Budi, & Rudy, 2014). The skin protects parts of the body from physical and mechanical disturbances that occurred outside of the body (Hadi, 2006; Nuzantry & Widayati, 2015). The disturbances from outside of the body are traction. harmful chemicals. pressure, friction, fungal infections, radiation, and UV exposure (Maulidya, 2019). Body injuries can be caused by explosions, electric shock, animal bites, changes in temperature, chemicals, and trauma by sharp or blunt objects (Darwis, Hardiningsih, & Nurlidar, 2013; Ningsih & Paturusi, 2015).

One of the wound healing processes is the vascular response where the blood vessels narrow to inhibit bleeding (Oktaria & Fazriesa. 2017). Povidone-iodine as the wound medicine is often used to accelerate the rate of the wound healing process and to reduce the risk of minor infections (Yufdel, Nasution, & Harahap, 2015; Zuhan, Rahman, & Januarman, 2016) because it has a low level of toxicity (Nurgolbiah, Kusharyanti, & Nurbaeti, 2016; Nursid, Wikanta, & Januar, 2017; Wikanta, Januar, & Nursid, 2017), has bactericidal nature, and is relatively inexpensive. However, the use of povidone-iodine often causes many side effects such as pyoderma (Sari & Setvawati, 2008; Simarmata, Meha, & Anom, 2020). Therefore, alternative medicine is needed by using natural derived ingredients from plants (Maulidya, 2019; Mutaqin, Noviani, Partasasmita, & Iskandar, 2016).

Plants that contain metabolite compounds can help the wound healing process (Fernandes, Maharani, Sunarta, & Rayan, 2018; Handayani, Sundu, & Karapa, 2017; Wijonarko, Anies, & Mardiono, 2016). The content of active substances such as flavonoids, saponins, and polyphenols in the kecombrang Sedian leaf extract gel is effective in healing rabbits' cut wounds (Ruslim, Anitasari, Ismail, Oli, & Yani, 2017).

Based on research by (Yunanda & Rinanda, 2016), onion extract is often used to heal the banana plants' wounds, such as leaves, flowers, pseudo-stems, tubers, and banana peels. Another research by (Onyenekwe, Okereke, & Owolewa, 2013), reveals that the ointments of Ambon banana stem extract accelerate the wound healing process. Bananas contain secondary metabolites in the form of alkaloids, glycosides, terpenoids, saponins, flavonoids, and tannins(Budianto & Basuki, 2018). Based on the statement above, it is necessary to research to test the Muli banana peels extract (Musa acuminata Colla) on the cut wound healing process on the back of mice.

METHODS

This research was conducted at the Zoology Laboratory of the Faculty of Mathematics and Natural Sciences of the University of Lampung, the Laboratory of Analytical and Instrumentation Chemistry of the Mathematics and Natural Sciences Faculty of the University of Lampung, and Pathology Laboratory Regional Veterinary Investigation and Testing Center (BPPV) Bandar Lampung in

February to April 2019. The tools used in this study included the maintenance tools for mice (cages, feeds, and drinking containers), calipers, analytical balance, scissors and shavers, scalpels, permanent markers, beaker cups, Erlenmeyer flask, measuring cups, stirring rods, pipettes drop, aluminum foil, plastic wrap, extraction equipment (blenders, ovens, filter paper, Buchner funnels, and rotary evaporators), and cameras for documentation.

The materials used in this research included 24 male mice (*Mus musculus*), Muli banana skin (*Musa acuminata*), 96% ethanol, povidone-

iodine, 2% lidocaine, chloroform, vegetable pellets to feed the mice, and tap water for the mice to drink. **The first** analysis of the obtained data the homogeneity test and then followed by the analysis of variance or ANOVA using the SPSS and Minitab programs.

RESULTS AND DISCUSSION

The length of the wound closure was measured using calipers. The following is the figure of the average percentage of the length of wound closure from day 1 to day 7.

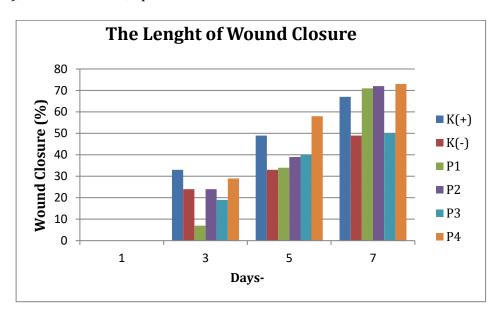

Figure 1. The Average Percentage of the Length of the Cut Wound Closure

Based on Figure 1, the average percentage of cut wound closure at day 1 was 0% because the wounds had just formed and the healing process had not occurred yet. After 7 days of treatment, the highest wound closure percentage was found in P4 with the average percentage of wound closure length reaching 73.25%. Consecutively, the second-highest wound closure percentage was obtained by P2 with the average percentage of 72% and then followed by P1 with the average percentage of wound closure length of 71.50%, K+ with the average percentage of wound closure length of 67.25%, P3 with the average percentage of wound closure length of 49.50%, and K- with the average percentage of wound closure length of 48.50%.

Wounds on mice smeared with 40% concentration of Muli banana peels ethanol extract had a faster recovery rate than the positive control (K+) smeared with *povidone-iodine* and negative control (K-) smeared with distilled water. ANOVA test results showed that there were no significant differences between treatments (p > 0.05). Based on data, the average wound healing time in mice for 14 days can be seen in Figure 2.

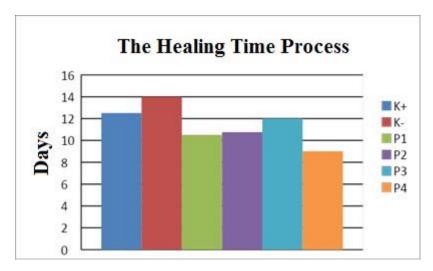

Figure 2. The Average Percentage of Wound Healing Time

Figure 2 shows that the fastest wound healing time occurred in treatment 4 (P4) with the average wound healing time within 9 days. Then consecutively, the wound healing time on treatment 1 (P1) was 10.5 days, the wound healing time on treatment 2 (P2) was 10.75 days, the wound healing time

on treatment 3 (P3) was 12 days, the wound healing time on positive control was 12.25, and the wound healing time on negative control (K-) was 14 days. ANOVA test results showed that there were no significant differences between treatments (p> 0.05).

Preparing the test animals. 24 male mice was grouped into 6 groups, namely positive control group [K+], negative control group [K-],

Preparing the test materials. Muli banana peels were cut into small pieces and then washed clean to remove the dirt that sticks under running water.

Making the cut wounds on the mice's back. Before the back of the mice was cut, the hair had been shaved clean using a razor or scissors.

Administering the extracts. The cut wounds in the K+ group (positive control) were smeared with povide iodine and the cut wounds in the K- group (normal control) were smeared with distilled water.

Making histology slides. One mouse was taken from each group of mice to make histological slides.

Macroscopic and microscopic observations. The observations covered the wound healing time, length measurements measured using calipers, hyperemic features, granulation, and crusting.

Figure 3. The Procedure for Administering the Muli Banana Peels Ethanol Extract

Musa acuminata contains bioactive compounds such as flavonoids 0.25%, tannins 67.59%, ascorbic acid 0.44%, saponins 14.49%, alkaloids 0.34% and lvcopene 0.006% (Puspitasari & Apriasari, 2017). Tannin compounds are compounds that have antioxidant properties. Excessive antioxidant activity in the wound healing process can inhibit the wound healing process (Kurahashi & Fujii, 2015).

Each experimental group experienced a healing process. The

positive control group was smeared with povidone-iodine. Povidone-iodine is a commonly used drug for wound healing because it is an antiseptic so that it helps to accelerate wound healing (Bigliardi et al., 2017). However, the negative control group also experienced the wound healing process even in a longer period because the body has the natural ability to protect and restore itself from injury (Govindam, Kuchi, Balekari, & Rani, 2011).

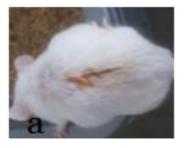

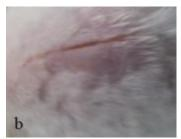

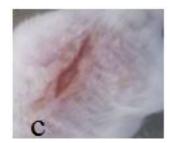

Figure 4. The Overview of Hyperemia, Granulation, and Crust

On the 5th-day, the wound on the back of the mice had begun to shrink proven by the formation of granulation and crusts marked by the formation of dried exudate or scab in each group. The observation on the 7th-day of the wound on the P4 group showed a sign of total wound healing with the absence of the attached crust as can be seen in Figure

5. Macroscopic observations were made by describing and scoring the results of the histology of mice's skin based on the description table. A 40x magnification microscope was utilized to see differences in results epithelialization, the formation of new blood vessels, and the number of inflammatory cells.

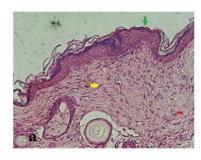

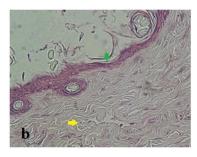

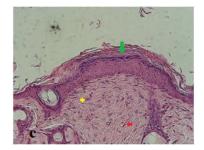

Biosfer: Jurnal Tadris Biologi, 11 (1) (2020) 17 - 25 Eriola Maulidya, M. Kanedi, Yulianty, Eti Ernawiati

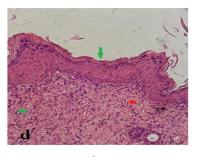

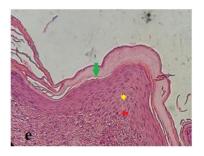

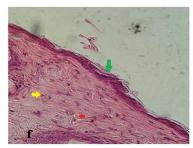

Description:

= Epitalization;

= Blood vessels;

🕆 = Inflammation

Figure 6. The image of the cross-sectional histology; (a) the cut wound smeared with povidone-iodine K +, (b) the cut wound smeared with distilled water K-, (c) the cut wound smeared with 10% of Muli banana peels ethanol extract, (d) the cut wound smeared with 20% of Muli banana peels ethanol extract (e) cut wound smeared with 30% of Muli banana peels ethanol extract, and (f) cut smeared with 40% of Muli banana peels ethanol extract.

Based on the results of the crosssectional histology of the skin of mice, the histological score of the skin can be made which can be seen in the table below.

Table 1. The Average Score of Cross-Sectional Histology on the Skin of Mice

Treatment -	Score			Total Score	avara aa
	A	В	С	Total Score	average
K +	3	2	1	6	2
K	2	1	1	4	1.3
P1	3	2	1	6	2
P2	3	3	1	7	2.3
P3	2	2	1	5	1.6
P4	3	3	2	8	2.6

Table 1 shows that normal epitalization occurred in the treatment group that was given Muli banana peels ethanol extract of 10%, 20%, and 40%. The epithelium is a protective tissue that protects the tissue underneath from external disturbances in the form of microbial mechanical or (Honari, Andersen, & Maibach, 2017). There were more than 2 new blood vessels found in the histology of the skin of the treatment group that was given the Muli banana peels ethanol extract of 20% and 40%. When the tissue is regenerating blood vessels, its function is to carry oxygen and nutrients to help heal wounds (Reinke & Sorg, 2012). There were 6-10 inflammatory cells per microscope field of view found in the skin histology of the

treatment group that was given Muli banana peels ethanol extract of 40%. Inflammatory cells show an inflammatory process that can function to avoid tissue from contamination caused by microorganisms (Panche, Diwan, & Chandra, 2016).

Active compounds contained in banana peels such as flavonoids act as bacterial growth inhibition. Besides, the flavonoids and the antioxidant activity can increase epitalization (Thakur, Jain, Pathak, & Sandhu, 2011). Saponins have antifungal properties, enhance the immune system, reduce the occurrence of blood clots and stimulate the formation of new epithelial cells, thereby, accelerating the process of reepitalization during the wound healing

process (Prasetyo, Wientarsih, & Priosoeryanto, 2010). Tannins serve as antimicrobial, antidiarrheal, and anthelmintic (Tiwari, Kumar, Kaur, Kaur, & Kaur, 2011).

Based on research by (Yunanda & Rinanda, 2016), metabolite compounds are good for wound healing by accelerating the formation granulation tissue, contraction of the wound, fibroblast maturation, and reducing hyperemia around the wound. Muli banana plant (Musa acuminate Colla) type AAA genome, is a plant that grows in Indonesia because it is much loved bv people from various backgrounds. Banana Muli is often served as a dessert in various events because it is sweet and small.

Besides, other parts of the banana plant such as leaves, flowers, pseudostems, tubers, and banana peels are often used for treatment (Onvenekwe et al., 2013). The Ambon banana stem extract ointment at a concentration of 20% can increase the number of infiltrations of inflammatory cells by improve neocapillary shape, accelerate the formation of fibroblasts, thus accelerating the wound healing process. Based on the statement above, it is necessary to research testing the extract of Muli banana peels (Musa acuminata Colla) on the wound healing process on the back of mice.

CONCLUSIONS AND SUGGESTIONS

Based on the results of the research, it can be concluded that the Muli banana (*Musa acuminata*) peels ethanol extract with a concentration of 40% was the best compared to positive and negative controls. Ethanol extract of Muli banana peels (*Musa acuminata*) has effects on the wound healing process, including the level of epitalization, the number of new blood vessels, and the number of inflammatory cells.

It is suggested for further researchers to conduct further research

on the ethanol extract of Muli banana peels. This research can be used as a reference for subsequent research.

REFERENCES

- Bigliardi, P.L., Alsagoff, S.A.L., El-Kafrawi, H.Y., Pyon, J.-K., Wa, C.T.C., Villa, M.A., 2017. Povidone iodine in wound healing: A review of current concepts and practices. Int. J. Surg. 44, 260–268. https://doi.org/10.1016/j.ijsu.2017.06.073
- Budianto, B.H., Basuki, E., 2018. Studi Toksisitas: Ekstrak Metanol Bonggol Pisang Ambon (Musa acuminata L. cv. Gros Michel) terhadap Aedes aegypti (Diptera: Culcidae). ASPIRATOR-J. Vector-Borne Dis. Stud. 10, 93–102.
- Darwis, D., Hardiningsih, L., Nurlidar, F., 2013. Karakteristik Sifat Fisika-Kimia Hidrogel Pvp-Madu-Gliserin Hasil Iradiasi Gamma. J. Ilm. Apl. Isot. Dan Radiasi 6.
- Fernandes, A., Maharani, R., Sunarta, S., Rayan, R., 2018. Karakteristik Kimia Dan Potensi Daun Tanaman Akar Bulou (Mikania Micrantha Kunth) Sebagai Obat Luka Tradisional. J. Penelit. Ekosistem Dipterokarpa 4, 109– 116.
- Govindam, S., Kuchi, M., Balekari, U., Rani, G.S., 2011. Screening Of Wound Healing Effect Of Bark Of 6.
- Hadi, U.K., 2006. Bioekologi Berbagai Jenis Serangga Pengganggu Pada Hewan Ternak Di Indonesia dan Pengendaliannya 1–13.
- Handayani, F., Sundu, R., Karapa, H.N., 2017. Uji Aktivitas Ekstrak Etanol

Biosfer: Jurnal Tadris Biologi, 11 (1) (2020) 17 - 25 Eriola Maulidya, M. Kanedi, Yulianty, Eti Ernawiati

- Biji Pinang (Areca catechu L.) Terhadap Penyembuhan Luka Bakar pada Kulit Punggung Mencit Putih Jantan (Mus musculus). J. Ilm. Manuntung 2, 154–160.
- Honari, G., Andersen, R.M., Maibach, H.I. (Eds.), 2017. Sensitive skin syndrome, Second edi. ed. CRC Press, Taylor & Francis Group, Boca Raton.
- Kurahashi, T., Fujii, J., 2015. Roles of Antioxidative Enzymes in Wound Healing. J. Dev. Biol. 3, 57–70. https://doi.org/10.3390/jdb3020057
- Maulidya, E., 2019. Uji Efektivitas Ekstrak Etanol Kulit Buah Pisang Muli (Musa acuminata Colla) Terhadap Lama Penyembuhan Luka Sayat Pada Mencit (Mus musculus Linnaeus, 1758).
- Mutaqin, A.Z., Noviani, E., Partasasmita, R., Iskandar, J., 2016. Studi etnobotani pemanfaatan jenisjenis tumbuhan yang digunakan sebagai obat oleh masyarakat Desa Pangandaran Kecamatan Pangandaran Kabupaten Pangandaran, in: Prosiding Seminar Nasional MIPA. pp. 55–61.
- Muthia, K., Titin, S., Neneng, A., 2019. Jagung Sebagai Masker Terhadap Kesehatan Kulit Wajah Kering Secara Alami 1.
- Ningsih, S., Paturusi, A.A.E., 2015. Uji efek penyembuhan gel ekstrak daun jarak merah (Jatropha gossypifolia Linn.) terhadap luka sayat pada kelinci (Oryctolagus cuniculus). J. Farm. UIN Alauddin Makassar 3, 104–110.

- Nurqolbiah, E., Kusharyanti, I., Nurbaeti, S.N., 2016. Uji Toksisitas Fraksi Air Impatiens balsamina Pada Tikus Betina Galur Sprague Dawley. Pharm. Sci. Res. PSR 1, 16–29.
- Nursid, M., Wikanta, T., Januar, H.I., 2017. Hubungan antara keberadaan duri dengan toksisitas karang lunak dan sponge. J. Penelit. Perikan. Indones. 11, 83–92.
- Nuzantry, J.K., Widayati, R.I., 2015. Efektivitas Campuran Ekstrak Aloe Vera Dan Olive Oil Dalam Formulasi Pelembab Pada Kekeringan Kulit. Faculty of Medicine.
- Oktaria, D., Fazriesa, S., 2017. Efektivitas Akupunktur untuk Rehabilitasi Stroke. J. Major. 6, 65–72.
- Onyenekwe, P.C., Okereke, O.E., Owolewa, S.O., 2013. Phytochemical screening and effect of Musa paradisiaca stem extrude on rat haematological parameters. Curr. Res. J. Biol. Sci. 5, 26–29.
- Panche, A.N., Diwan, A.D., Chandra, S.R., 2016. Flavonoids: an overview. J. Nutr. Sci. 5, e47. https://doi.org/10.1017/jns.2016.41
- Prasetyo, B.F., Wientarsih, I.,
 Priosoeryanto, B.P., 2010.
 Aktivitas Sediaan Gel Ekstrak
 Batang Pohon Pisang Ambon
 dalam Proses Penyembuhan Luka
 pada Mencit 11, 4.
- Puspitasari, D., Apriasari, M.L., 2017. Analysis of traumatic ulcer healing time under the treatment of the Mauli banana (Musa acuminata) 25% stem extract gel.

Biosfer: Jurnal Tadris Biologi, 11 (1) (2020) 17 - 25 Eriola Maulidya, M. Kanedi, Yulianty, Eti Ernawiati

- Padjadjaran J. Dent. 29. https://doi.org/10.24198/pjd.vo l29no1.11598
- Putrinda, A.F., Budi, H., Rudy, A., 2014.

 Untuk Mendiagnosa Penyakit
 Kulit Pada Manusia Dengan
 Menggunakan Metode Certainty
 Factor (Studi Kasus Tempat
 Praktek dr. Diyanto Wirawan, Sp
 . KK). J. Nas. Pendidik. Tek.
 Inform. JANAPATI 3, 110–117.
- Reinke, J.M., Sorg, H., 2012. Wound Repair and Regeneration. Eur. Surg. Res. 49, 35-43. https://doi.org/10.1159/00033 9613
- Ruslim, A.K., Anitasari, S., Ismail, S., Oli, E.M., Yani, S., 2017. Effect of African leaves extract (Vernonia amygdalina Del.) on wound healing velocity after tooth extraction in Rattus norvegicus. J. Sains Dan Kesehat. 1, 408–414.
- Sari, L.M., Setyawati, T., 2008. Manifestasi Behçet disease yang parah dan komplikasi perawatannya dalam rongga mulut. J. Dent. Indones. 15, 111– 120.
- Simarmata, Y.T., Meha, M.P.M., Anom, I.D.M., 2020. Laporan Kasus: Penanganan Transmissible Venereal Tumor Pada Anjing Lokal Di Anom Vet Clinic. J. Kaji. Vet. 8, 92–101.
- Thakur, R., Jain, N., Pathak, R., Sandhu, S.S., 2011. Practices in Wound Healing Studies of Plants. Evid. Based Complement. Alternat. Med. 2011, 1–17. https://doi.org/10.1155/2011/438056

- Tiwari, P., Kumar, B., Kaur, M., Kaur, G., Kaur, H., 2011. Phytochemical screening and extraction: a review. Int. Pharm. Sci. 1, 98–106.
- Wijonarko, B., Anies, A., Mardiono, M., 2016. Efektvitas Topikal Salep Ekstrak Binahong (AnrederaCordifolia (Tenore) Steenis) terhadap **Proses** Penyembuhan Ulkus Luka Diabetik pada Tikus Wistar Novergicus). J. Ilm. (Rattus Kesehat. 9, 96955.
- Wikanta, T., Januar, H.I., Nursid, M., 2017. Uji aktivitas antioksidan, toksisitas, dan sitotoksisitas ekstrak Alga Merah Rhodymenia palmata. J. Penelit. Perikan. Indones. 11, 41–49.
- Yufdel, Y., Nasution, S.K., Harahap, S., 2015. Perbedaan Pengaruh Perawatan Luka Menggunakan Povidone Iodine Dan Eusol Terhadap Penyembuhan Luka Perineum Pada Pasien Post Partum Di Rs Fajar Medan Tahun 2015. J. Ilm. PANNMED Pharm. Anal. Nurse Nutr. Midwivery Environ. Dent. 10, 111–120.
- Yunanda, V., Rinanda, T., 2016. Aktivitas penyembuhan luka sediaan topikal ekstrak Bawang Merah (Allium cepa) terhadap luka sayat kulit Mencit (Mus musculus). J. Vet. Desember 17, 606–614.
- Zuhan, A., Rahman, H., Januarman, J., 2016. Profil Penanganan Luka pada Pasien Trauma di Instalasi Gawat Darurat Rumah Sakit Umum Provinsi Nusa Tenggara Barat. J. Kedokt. 5, 21–21.